

Table of Contents

LEG

FASCIAL COMPARTMENTS OF LEG

3

5

LEG

- ago - drive
- ducere - lead
- pareo - come forth
- plicare - fold
- pluerere - flow
- possum - able
- propio - come near (proach)
- rego - straight
- sto - stand
- tentare - try

jog	  Jog
wander	  wander
roam	

climb	  Climb
skip	  Skip
hop	  Hop
jump	 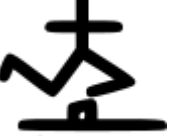 Jump

Dance	  Dance
Travel	

tibia	

tibia	
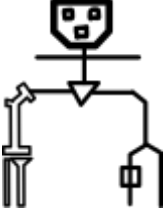

fibula	
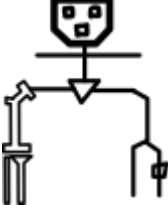

thigh	
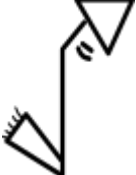

calf	

crus	
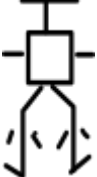

shin	
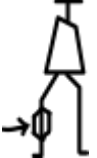

knee	

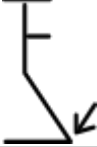

poples	
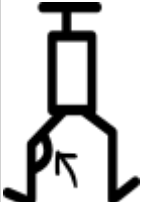

pelvic bone	
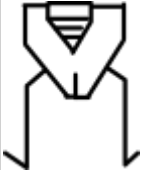

pelvic girdle	
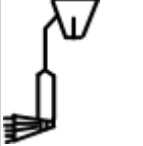

pelvis	
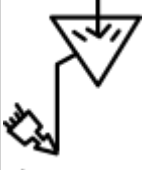

ilium	
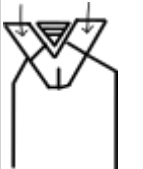

ischium	
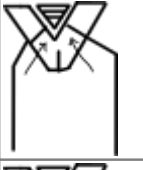

pubis	
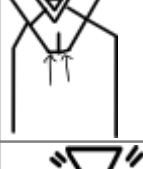

hip	

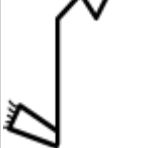

FASCIAL COMPARTMENTS OF LEG

Compartment	Muscles	Neurovascular structures
Anterior compartment	Tibialis anterior	Deep fibular (peroneal) nerve and anterior tibial vessels
	Extensor hallucis longus	
	Extensor digitorum longus	
	Peroneus tertius	
Lateral compartment	Fibularis longus	Superficial fibular (peroneal) nerve and fibular artery
	Fibularis brevis	

Compartment	Muscles	Neurovascular structures
Deep posterior compartment	Tibialis posterior	Tibial nerve , posterior tibial artery and posterior tibial vessels such as the fibular artery
	Flexor hallucis longus	
	Flexor digitorum longus	
	Popliteus	
Superficial posterior compartment	Gastrocnemius	Tibial nerve
	Soleus	
	Plantaris	

From:

<http://www.source.mantrakshar.co.in/> - Kshtrgyn

Permanent link:

<http://www.source.mantrakshar.co.in/doku.php/en/leg?rev=1654959975>Last update: **2022/06/11 15:06**