

Table of Contents

LEG

3

FASCIAL COMPARTMENTS OF LEG

5

LEG

- rego - straight
- ago - drive
- plicare - fold
- tentare - try
- ducere - lead
- possum - able
- pluere - flow

jog	  Jog
wander	 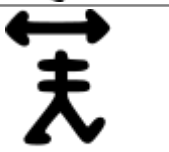 wander
roam	

climb	  Climb
skip	  Skip
hop	  Hop
jump	  Jump
Dance	  Dance

Travel	
tibia	
tibia	
fibula	
thigh	
calf	
crus	
shin	
knee	
poples	
pelvic bone	



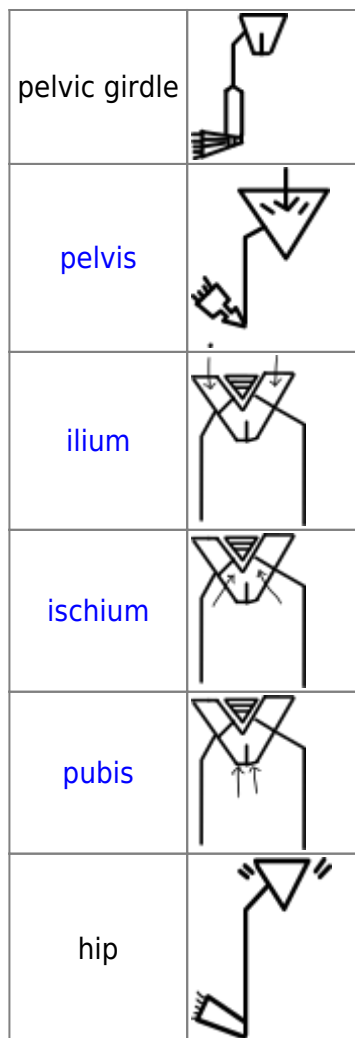

FASCIAL COMPARTMENTS OF LEG

Compartment	Muscles	Neurovascular structures
Anterior compartment	Tibialis anterior	Deep fibular (peroneal) nerve and anterior tibial vessels
	Extensor hallucis longus	
	Extensor digitorum longus	
	Peroneus tertius	
Lateral compartment	Fibularis longus	Superficial fibular (peroneal) nerve and fibular artery
	Fibularis brevis	
Deep posterior compartment	Tibialis posterior	Tibial nerve, posterior tibial artery and posterior tibial vessels such as the fibular artery
	Flexor hallucis longus	
	Flexor digitorum longus	
	Popliteus	
Superficial posterior compartment	Gastrocnemius	Tibial nerve
	Soleus	
	Plantaris	

From:

<http://www.source.mantrakshar.co.in/> - **Kshtrgyn**

Permanent link:

<http://www.source.mantrakshar.co.in/doku.php/en/leg?rev=1654959709>

Last update: **2022/06/11 15:01**

