

Table of Contents

ARM 3

ARM

- anterior arm
- Posterior arm

POSTERIOR ARM MUSCLES AND SPACES



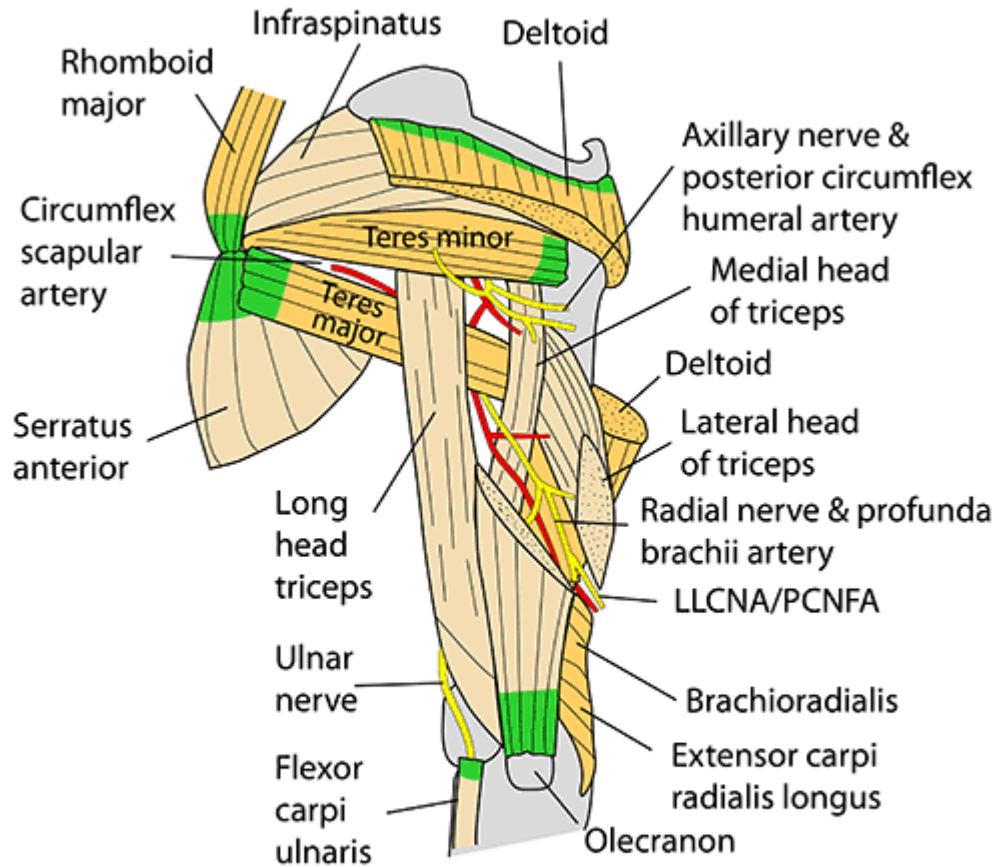

LLCNA - Lower lateral cutaneous nerve of arm
PCNFA - Posterior cutaneous nerve of forearm

QUADRANGULAR AND TRIANGULAR SPACES

Viewed from
in front



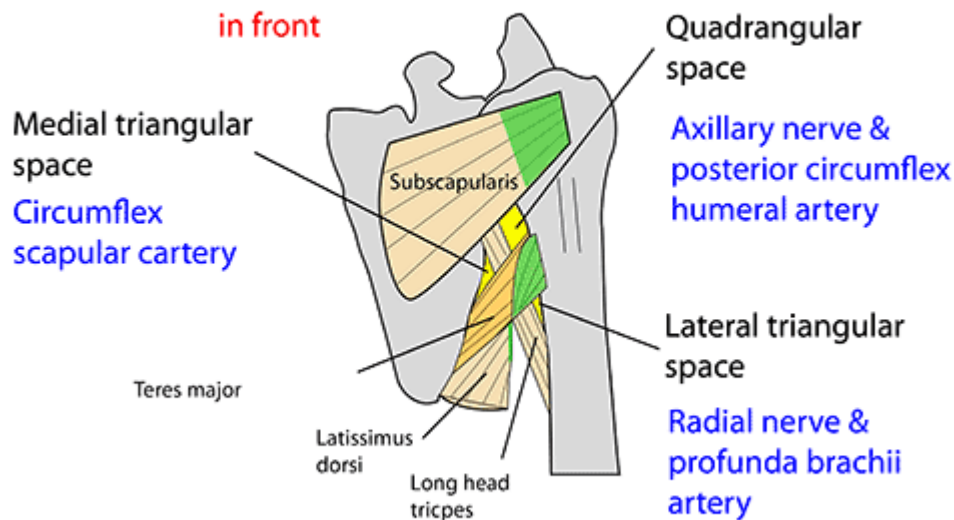

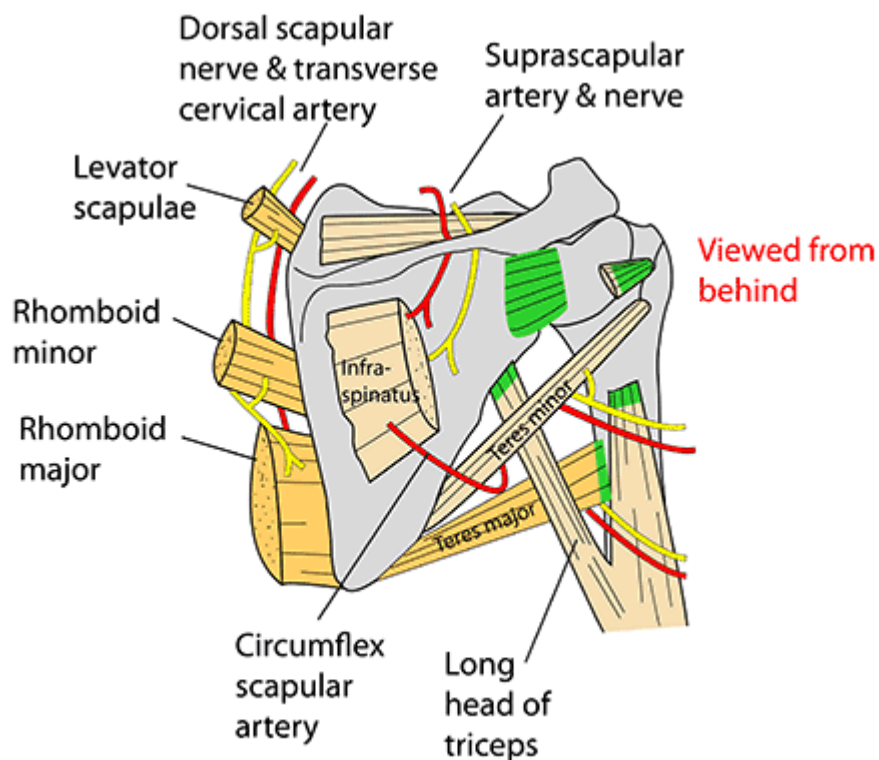

Viewed from
behind

AXIAL (CROSS) SECTION OF MID RIGHT ARM VIEWED FROM BELOW



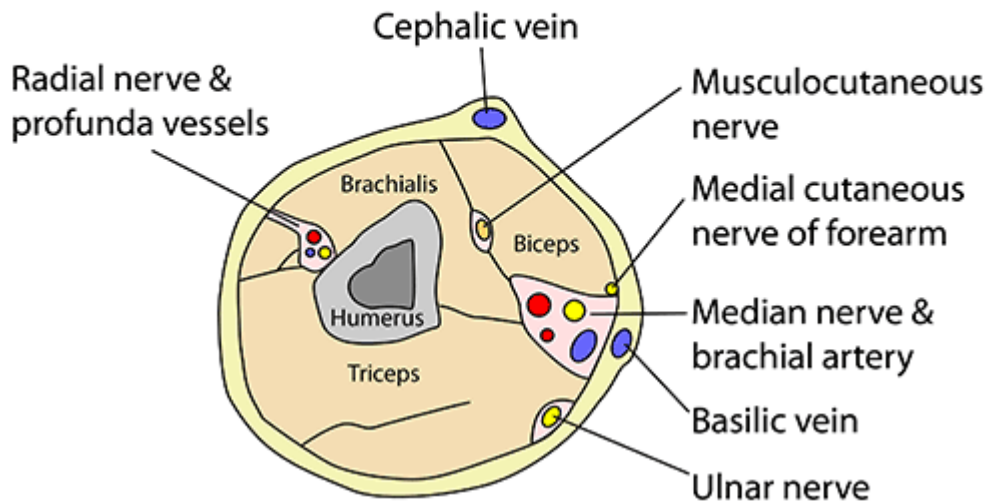

RELATIONS OF BRACHIAL ARTERY

Medial: Upper half - ulnar nerve, basilic vein
Lower half - median nerve

Lateral: Upper half - median nerve, biceps
Lower half - biceps

Posterior: Upper third - triceps
Middle third - coracobrachialis
Lower third - brachialis

QUADRANGULAR AND TRIANGULAR SPACES



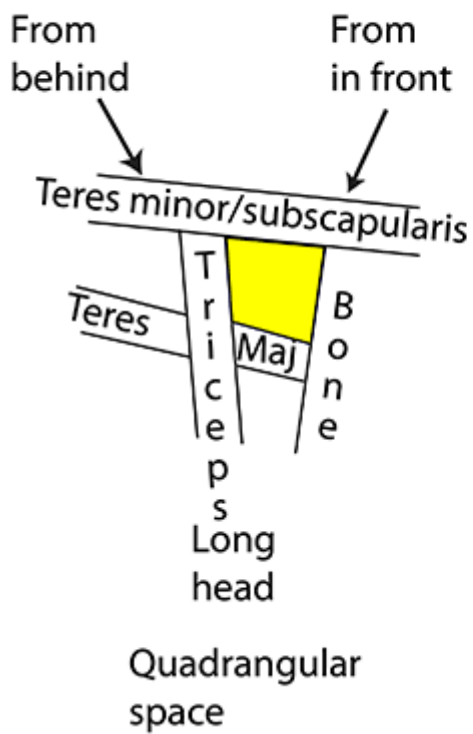

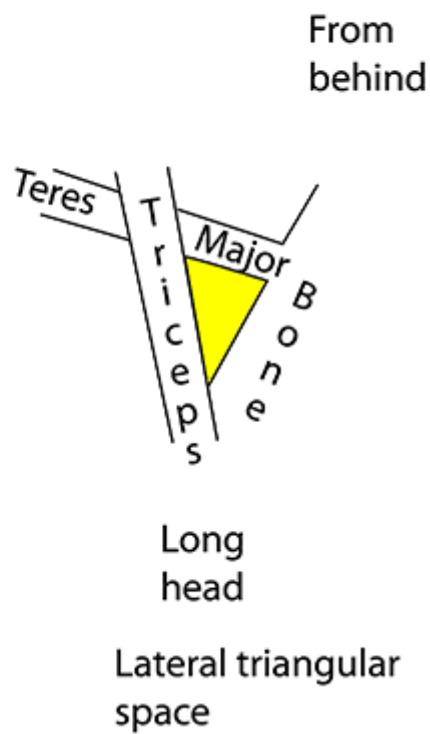

AXIAL (CROSS) SECTION OF MID RIGHT ARM VIEWED FROM BELOW



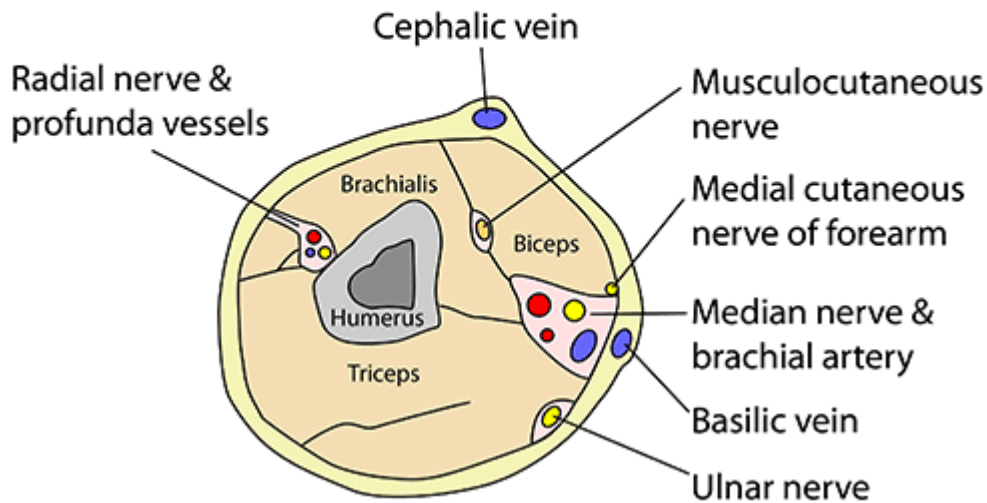

RELATIONS OF BRACHIAL ARTERY

Medial: Upper half - ulnar nerve, basilic vein
Lower half - median nerve

Lateral: Upper half - median nerve, biceps
Lower half - biceps

Posterior: Upper third - triceps
Middle third - coracobrachialis
Lower third - brachialis

From:

<http://www.source.mantrakshar.co.in/> - Kshtrgyn

Permanent link:

<http://www.source.mantrakshar.co.in/doku.php/en/arm?rev=1657015585>

Last update: **2022/07/05 10:06**

